## Calodium hepaticum in Jungle Cats (Felis chaus) in Sri Lanka

Anjana C. Karawita, 1,2,8 Vijitha P. Perera, 2,3 Salika Perera, 2,4 Dinusha S. de Silva, Waruni R. Jayaweera, Chelsea G. Himsworth, 5,6 Trent K. Bollinger, 6,7 and Panduka. de S. Gunawardena 1,2 1 Department of Veterinary Pathobiology, University of Peradeniya, Peradeniya, 20400, Sri Lanka; Sri Lanka Wildlife Health Centre, Faculty of Veterinary Medicine and Animal Science, University of Peradeniya, Peradeniya, 20400, Sri Lanka; Health Centre, Faculty of Veterinary Medicine and Animal Science, University of Peradeniya, Peradeniya, 20400, Sri Lanka; Elephant Transit Home, Department of Wildlife Conservation, Udawalawe, 70190, Sri Lanka; Veterinary Research Institute, Gannoruwa, 20400, Sri Lanka; Animal Health Center, British Columbia Ministry of Agriculture, 1767 Angus Campbell Road, Abbotsford, British Columbia, V3G 2M3, Canada; Canadia Wildlife Health Co-operative, University of Saskatchewan, 52 Campus Drive, Saskaton, Saskatchewan, S7N 5B4, Canada; Western College of Veterinary Medicine, University of Saskatchewan, 52 Campus Drive, Saskaton, Saskatchewan, S7N 5B4, Canada; Corresponding author (email: ackarawita@yahoo.com)

ABSTRACT: Calodium hepaticum infection is rarely reported in carnivores. We describe two cases of *C. hepaticum* infection, causing liver lesions, in wild jungle cats (*Felis chaus*) in Sri Lanka.

Calodium hepaticum (syn Capillaria hepatica) is a zoonotic nematode parasite with a worldwide distribution (Fuehrer et al. 2011). It has a direct life cycle whereby adult worms reside within the hepatic parenchyma of the host and deposit eggs which are released to the environment after death (through decay, cannibalism, predation, or scavenging) and become infective. Rodents are the main host, and infection has been identified in a wide range of animals (Spratt and Singleton 2001) including domestic cats (Felis catus). A spurious infection was reported in captive Pallas's cats (Otocolobus manul; Basso et al. 2005). The parasite has a wide geographic and host distribution and a high prevalence (>50%) in some rodent populations (Fuehrer 2014). Infection is seldom detected in carnivores and is rarely associated with significant pathologic changes. We describe two cases of C. hepaticum infection leading to liver lesions in jungle cats (Felis chaus) in Sri Lanka.

Two adult female jungle cats were found alive but comatose near the Udawalawe National Park (6°28′N, 80°53′E), Department of Wildlife Conservation in Sri Lanka in August 2015 and January 2016. Both animals, which had traumatic injuries probably due to vehicular accidents, subsequently died and were subjected to a complete necropsy.

Both cats were emaciated, with serous atrophy of adipose tissue and moderate

muscle wasting. The livers were firm, yellow-brown, and caudally displaced due to diffuse hepatomegaly (Fig. 1A). On microscopic examination, the parenchyma was expanded and effaced by innumerable, bioperculated nematode eggs morphologically consistent with *C. hepaticum* (Fig. 1B; Chitwood and Lichtenfels 1972). The eggs were embedded in dense collagenous tissue and were associated with a mild mixed inflammatory response. Remaining hepatocytes were variably atrophic. Given the extent of the severity of the hepatic lesions and lack of other significant findings, *C. hepaticum* infection is the most likely cause of the emaciation.

Infection with *C. hepaticum* previously has not been reported in jungle cats. Jungle cats have a wide distribution in Asia and the Middle East and also occur in the Nile Valley in Africa (Duckworth et al. 2008). They have been observed in many different agricultural and forested areas, often close to human habitations (Mukherjee 1998). The jungle cat is one of four species of native wild felids: jungle cat, Sri Lankan leopard (Panthera pardus), fishing cat (Prionailurus viverrinus), and rusty-spotted cat (Prionailurus rubiginosus), that occur in Sri Lanka. Wild cat populations in general are declining due to anthropogenic factors including habitat degradation, snaring, nonselective trapping, and poisoning (Duckworth et al. 2008). Rodents are the main component of the jungle cat diet (Mukherjee et al. 2004), and anthropogenic habitat changes that alter rodent assemblages might have impacts on food sources for this species. If jungle cats are susceptible to C.

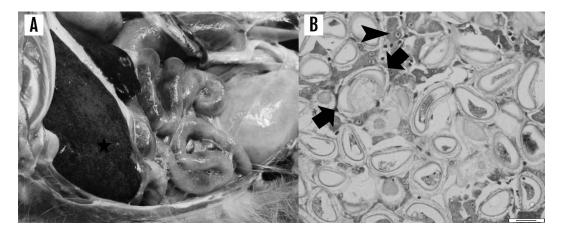

FIGURE 1. Infection of the liver of the jungle cat (Felis chaus) with Calodium hepaticum: (A) Caudal displacement of the liver due to hepatomegaly (asterisk). (B) Bioperculated (arrows) oval eggs with anisotropic shell walls within the hepatic parenchyma consisted of atrophied hepatocytes (arrowhead). H&E. Bar=20 µm.

hepaticum, then changing rodent assemblages might also affect the dynamics of this parasite in jungle cats. Infection with C. hepaticum was reported in greater bandicoot rats (Bandicota indica) in Sri Lanka (Dissanaike and Paramananthan 1961), a species that adapts easily to disturbed landscapes and has been increasing in number and range in response to farmland expansion in Sri Lanka (Yapa 2013). Although the prevalence and population-level significance of this parasite in rodent and carnivore hosts in Sri Lanka is not known, the potential for C. hepaticum to result in significant pathologic lesions and systemic illness in threatened carnivore species deserves further consideration and study.

We received funding from Canada's International Development Research Centre through the project entitled "Building Research Excellence in Wildlife and Human Health in Sri Lanka."

## LITERATURE CITED

Basso W, Edelhofer R, Zenker W, Möstl K, Kübber-Heiss A, Prosl H. 2005. Toxoplasmosis in Pallas' cats (Otocolobus manul) raised in captivity. Parasitology 130-293-299

Chitwood M, Lichtenfels JR. 1972. Identification of parasitic metazoa in tissue sections. Exp Parasitol 32:407–519. Dissanaike AS, Paramananthan DC. 1961. On Capillaria hepatica infection in the Ceylon bandicoot Bandicota malabarica. Ceylon Vet 1 9:9–11.

Duckworth JW, Steinmetz R, Sanderson J, Mukherjee S. 2008. Felis chaus. The IUCN Red List of Threatened Species 2008: e.T8540A12915235. http://dx.doi.org/10.2305/IUCN.UK.2008.RLTS.T8540A12915235.en. Accessed February 2016.

Fuehrer HP. 2014. An overview of the host spectrum and distribution of Calodium hepaticum (syn. Capillaria hepatica): Part 1—Muroidea. Parasitol Res 113:619– 640.

Fuehrer HP, Igel P, Auer H. 2011. Capillaria hepatica in man—An overview of hepatic capillariosis and spurious infections. Parasitol Res 109:969–979.

Mukherjee S. 1998. Cats: Some large, many small. *Envis Bull* 1:5–13.

Mukherjee S, Goyal S, Johnsingh A, Leite Pitman M. 2004. The importance of rodents in the diet of jungle cat (*Felis chaus*), caracal (*Caracal caracal*), and golden jackal (*Canis aureus*) in Sariska Tiger Reserve, Rajasthan, India. *J Zool* 262:405–411.

Spratt DM, Singleton GR. 2001. Hepatic capillariasis. In: Parasitic diseases of wild mammals. 2nd Ed., Samuel WM, Pybus MJ, Kocan AA, editors. Iowa State University Press, Ames, Iowa, pp. 365–379.

Yapa A. 2013. Greater bandicoot rat Bandicota indica. In: The mammals of Sri Lanka. 1st Ed. Yapa A, Ratnavira G, editors. Field Ornithology Group of Sri Lanka, Department of Zoology, University of Colombo, Colombo 3, Sri Lanka, pp. 235–237.

Submitted for publication 23 February 2016. Accepted 2 May 2016.